# What is the best diagnosis?

- A. Eccrine poroma
- B. Verruca vulgaris
- C. Verrucous carcinoma
- D. Hyperplastic actinic dermatosis
- E. Inverted follicular keratosis

# Inverted Follicular Keratosis

Downward invagination of keratinocytes



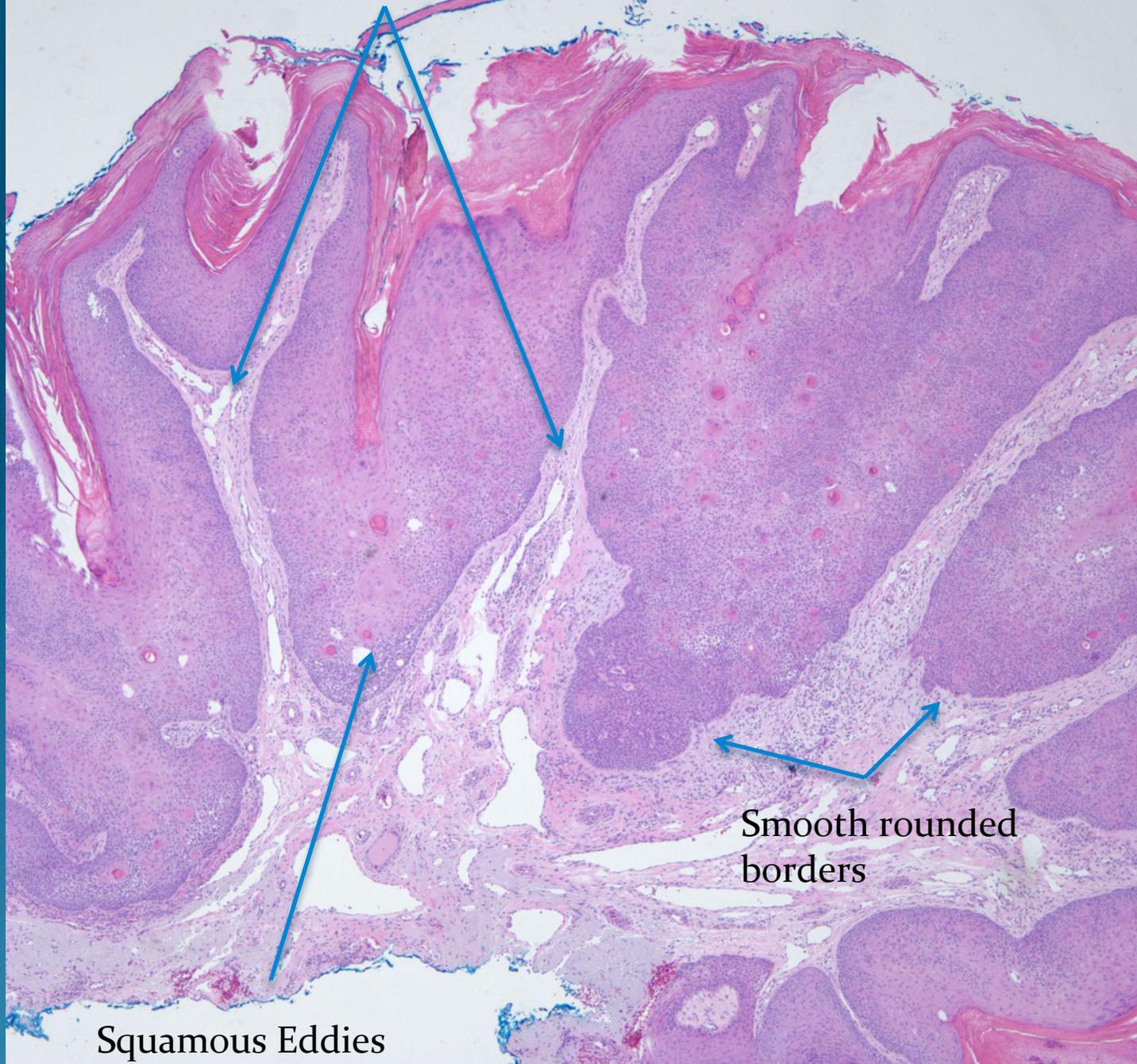

Smooth rounded borders

Squamous Eddies